ORIGINAL RESEARCH

Open Access

Dental artifacts in the head and neck region: implications for Dixon-based attenuation correction in PET/MR

Claes N Ladefoged¹, Adam E Hansen¹, Sune H Keller¹, Barbara M Fischer¹, Jacob H Rasmussen², Ian Law¹, Andreas Kjær¹, Liselotte Højgaard¹, Francois Lauze³, Thomas Beyer⁴ and Flemming L Andersen^{1*}

* Correspondence: flemming.andersen@regionh.dk ¹Department of Clinical Physiology, Nuclear Medicine and PET, Rigshospitalet, University of Copenhagen, Blegdamsvej 9, 2100 Copenhagen East, Denmark Full list of author information is available at the end of the article

Abstract

Background: In the absence of CT or traditional transmission sources in combined clinical positron emission tomography/magnetic resonance (PET/MR) systems, MR images are used for MR-based attenuation correction (MR-AC). The susceptibility effects due to metal implants challenge MR-AC in the neck region of patients with dental implants. The purpose of this study was to assess the frequency and magnitude of subsequent PET image distortions following MR-AC.

Methods: A total of 148 PET/MR patients with clear visual signal voids on the attenuation map in the dental region were included in this study. Patients were injected with [¹⁸F]-FDG, [¹¹C]-PiB, [¹⁸F]-FET, or [⁶⁴Cu]-DOTATATE. The PET/MR data were acquired over a single-bed position of 25.8 cm covering the head and neck. MR-AC was based on either standard MR-AC_{DIXON} or MR-AC_{INPAINTED} where the susceptibility-induced signal voids were substituted with soft tissue information. Our inpainting algorithm delineates the outer contour of signal voids breaching the anatomical volume using the non-attenuation-corrected PET image and classifies the inner air regions based on an aligned template of likely dental artifact areas. The reconstructed PET images were evaluated visually and quantitatively using regions of interests in reference regions. The volume of the artifacts and the computed relative differences in mean and max standardized uptake value (SUV) between the two PET images are reported.

Results: The MR-based volume of the susceptibility-induced signal voids on the MR-AC attenuation maps was between 1.6 and 520.8 mL. The corresponding/resulting bias of the reconstructed tracer distribution was localized mainly in the area of the signal void. The mean and maximum SUVs averaged across all patients increased after inpainting by 52% (\pm 11%) and 28% (\pm 11%), respectively, in the corrected region. SUV underestimation decreased with the distance to the signal void and correlated with the volume of the susceptibility artifact on the MR-AC attenuation map.

Conclusions: Metallic dental work may cause severe MR signal voids. The resulting PET/MR artifacts may exceed the actual volume of the dental fillings. The subsequent bias in PET is severe in regions in and near the signal voids and may affect the conspicuity of lesions in the mandibular region.

Keywords: PET/MRI; Attenuation correction; Metal artifacts; Quantification; Inpainting



© 2015 Ladefoged et al.; licensee Springer. This is an Open Access article distributed under the terms of the Creative Commons Attribution License (http://creativecommons.org/licenses/by/4.0), which permits unrestricted use, distribution, and reproduction in any medium, provided the original work is properly credited.

Background

PET is a powerful and accurate diagnostic imaging method for the assessment of oncology patients [1]. Combined positron emission tomography/computed tomography (PET/CT) has been shown to provide intrinsically aligned functional and anatomical image information from a single patient's examination [2]. Combined PET/CT imaging offers the additional advantage of using the CT images for noise-limited attenuation correction (CT-based attenuation correction, CT-AC) [3]. The accuracy of the CT-AC is limited by beam-hardening artifacts caused by the significantly higher photon absorption from high-Z materials compared with low-Z materials (e.g., soft tissues) at CT energies [4].

Recently, combined PET/MR systems have become available to clinical users [5] and found to be of value in cancer imaging [6–9]. Combined PET/MR helps present PET information in the context of sequentially or simultaneously acquired MR data. However, in the absence of CT or traditional transmission sources in PET/MR systems, the MR images are also used for MR-based AC (MR-AC) [10]. The susceptibility effects arising from metal implants may challenge the accuracy of MR-AC [11–14]. This leads to signal voids translating into artifactual attenuation values equal to air in the proximity of the implants. This could affect response assessment where correct attenuation correction is required in order to allow for quantitative evaluation [15]. More specifically, there will be an underestimation of PET activity after attenuation maps. Reversely, the scatter will be undercorrected leading to an overestimation of PET activity. These two effects will have opposite effects, although the lack of attenuation will likely be the dominant effect in areas of the susceptibility artifacts.

One particular common metal artifact in MR, also well known from CT and PET/CT, relates to dental fillings and metal braces [11,13]. These artifacts have implications for, among others, tumor imaging in the head and neck region. Head and neck cancer ranks among the ten most common malignant diseases [16]. Patients suffering from head and neck cancer may benefit from PET/MRI-based workup, since MR provides a better soft tissue contrast than CT in this region [17], which has made it the modality of choice for imaging tumors of the oral cavity [18] and pharynx [19].

The aim of this study was to assess the prevalence and magnitude of regional and absolute bias in PET activity as a result of ignoring susceptibility artifacts in the dental region during MR-AC of combined PET/MR images of the head and head/neck. The clinical data from neurology and oncology patients with dental artifacts of different sizes were employed.

Methods

Patients

Data sets were gathered retrospectively from the patient cohort imaged with the combined PET/MR (Siemens Biograph mMR, Siemens Healthcare, Erlangen, Germany) at our institution between February 2012 and September 2013. During this period, 339 patients presented with a clinical indication for a PET/MR examination of the brain or the head and neck region. The total number of patients showing artifacts in the form of signal voids on MR-AC attenuation maps was counted and selected for manual region of interest (ROI) delineation and analysis. The studies were approved by the

local Ethics committee and all patients gave informed consent (approval no. H-3-2012-072, SJ-214/28.464).

Imaging protocol

Patients were injected with [¹⁸F]-FDG, [¹¹C]-Pittsburgh compound B (PiB), O-2-([¹⁸F]fluoroethyl)-L-tyrosine (FET), [⁶⁴Cu]-DOTATATE, or [⁶⁸Ga]-DOTATOC (see Table 1). Patients were positioned on the fully integrated PET/MR system (Biograph mMR, Siemens Healthcare) [20]. All patients were positioned head-first, with their arms down, and data was acquired over a single-bed position of 25.8 cm covering the head and neck. Standard MR-based attenuation maps (MR-AC_{DIXON}) were derived using the Dixon VIBE sequence [21]. For the purpose of this study, the PET data from the PET/MR acquisition were corrected for attenuation using MR-AC_{DIXON} as well as an attenuation map where dental artifacts had been automatically corrected (MR-AC_{INPAINTED}). The PET images were reconstructed with and without MR-AC using 3D ordinary Poissonordered subset expectation maximization (OP-OSEM) (three iterations, 21 subsets, 4-mm Gaussian post filtering) on 344×344 matrices ($2.1 \times 2.1 \times 2.0$ mm voxels) into the resulting images PET_{DIXON} and PET_{INPAINTED}. The Dixon-water image and the MR-AC attenuation maps were reconstructed on $192 \times 126 \times 128$ matrices ($2.6 \times 2.6 \times 3.1 \text{ mm}^3$ voxels). For the purpose of ROI delineation, a sagittal T1-weighted (T1w) MPRAGE was used, with a matrix size of $512 \times 512 \times 192$ ($0.5 \times 0.5 \times 1 \text{ mm}^3$ voxels).

Corrected attenuation map: inpainting

Artifacts that exceeded the anatomical boundary and those that did not were corrected differently. Figure 1 illustrates the separation of patients by semi-automatic investigations of the connected neighborhoods for each artifact into two groups. In Group_{INNER}, the signal voids were enclosed within the anatomical boundary (n = 76, Figure 1A), and in Group_{OUTER}, the signal voids exceeded the anatomical boundary (n = 72, Figure 1B). The steps of the algorithm [22] are illustrated in Figure 2. In short, the method initially delineates the outer contour of the artifacts in Group_{OUTER} by a previously published algorithm [22] based on the original level set segmentation algorithm by Chan and Vese [23]. The algorithm is extended such that it punishes deviations between MR-AC_{DIXON} and the non-attenuation-corrected (NAC)-PET image. In areas with a signal void on MR-AC_{DIXON}, the outer contour follows the area on NAC-PET, representing the edge, and closes any signal void breaching the boundary. The signal voids now closed by the found boundary were filled with a value representing the attenuation of soft tissue (0.1 cm⁻¹). In areas without signal voids, the contour follows MR-AC_{DIXON}.

Tracer	Number of patients	Dose [MBq ± std]	Median post injection time [min] (range)
[¹⁸ F]-FDG (brain)	75	203 ± 16	51 (35 to 141)
[¹⁸ F]-FDG (head/neck)	25	358 ± 59	129 (100 to 181)
[¹¹ C]-PiB	20	447 ± 151	43 (36 to 86)
[¹⁸ F]-FET	19	211 ± 11	22 (0 to 89)
[⁶⁴ Cu]-DOTATATE	4	197 ± 18	83 (75 to 88)
[⁶⁸ Ga]-DOTATOC	1	144	62

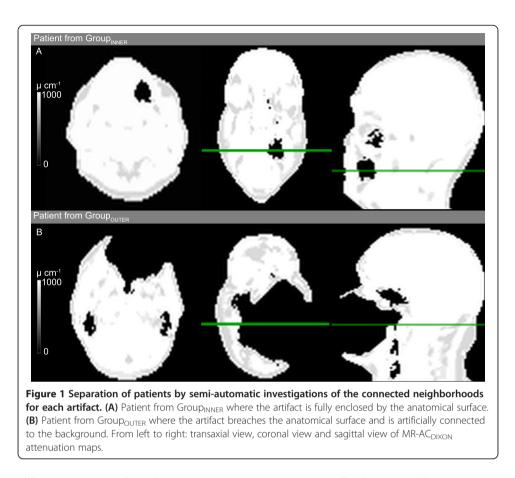

All parameters used in the segmentation were automatically determined by inspecting the PET signal outside MR-AC_{DIXON}. No preprocessing was performed on the patients in $\text{Group}_{\text{INNER}}$, as the anatomical boundary is not breached by the signal void.

Then for both groups, the method attempts to correct the signal voids within the anatomical boundary in a two-step process. First, the Dixon-water image of the patient was aligned with an atlas where the oral cavity had been masked. The atlas represents the Dixon-water image averaged across 30 patients without dental artifacts. By investigating the area where no patients had signal voids, it was possible to identify the boundaries of the oral cavity. Second, all signal void regions overlapping with the mask were filled with a value representing the attenuation of soft tissue (0.1 cm⁻¹), thereby assuming that noticeable signal voids in the dental region result from metallic dental

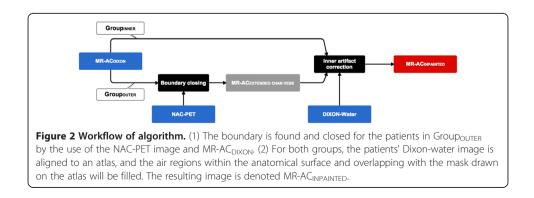

implants only. Third, all partly filled signal voids were inspected automatically. Those filled more than 80% of the total volume were filled completely, and those filled less than 10% were considered an error and therefore reversed. This was done to complete artifact voids extending outside the oral cavity mask or to compensate for smaller errors in the registration to the atlas. The high threshold of 80% was chosen such that the sinuses did not get filled if these were connected to the dental artifact regions.

Image analysis

All MR-AC_{INPAINTED} attenuation maps were visually inspected to ensure that the inpainting was performed correctly. For patients where the metal-implant-induced signal void were connected to the sinuses, we used the T1w MR image and an aligned CT image when available, to inspect the accuracy of the correction. Visual and quantitative analyses of the reconstructed PET images from the PET/MR examinations following MR-AC with MR-AC_{DIXON} and MR-AC_{INPAINTED} were performed. To assess the potential effects in the dental region and further away, four ROIs were delineated manually in reference regions (Additional file 1: Figure S1) seen on transaxial T1w images (tongue, lower tongue, and masticatory muscle; the latter a combination of left and right sub-ROIs) and PET_{INPAINTED} images (cerebellum) using the Mirada software (version XD3.4, Mirada Medical Ltd, New Road, Oxford, UK). If the patient did not have a T1w image due to older imaging protocols (28/148 patients), ROIs were defined on the Dixonwater image instead. In cases where the lack of MR signal prevented ROI delineation, the ROIs were defined on PET_{INPAINTED} instead. For each patient and image reconstruction, the mean PET activity concentration was calculated for the fully inpainted area as well as for each of the four ROIs following correction. The size of each of the artifacts was measured. We also calculated the relative differences (mean and max):

$$\varepsilon_x^{rel} = \frac{SUV_x^{DIXON} - SUV_x^{INPAINTED}}{SUV_x^{INPAINTED}} \times 100\%$$
(1)

and the absolute differences:

$$\varepsilon_r^{abs} = SUV_r^{DIXON} - SUV_r^{INPAINTED}, \tag{2}$$

for all patients and ROIs, where x denotes mean or max SUV of PET_{DIXON} and PET_{INPAINTED}, respectively.

The Kolmogorov-Smirnov test was performed to test for a normal distribution of SUV_{MEAN} values. Since data were not normally distributed, a Wilcoxon signed-rank test for matched pairs was applied to test for differences in SUV_{MEAN} between ROIs in PET_{DIXON} and $PET_{INPAINTED}$; p < 0.05 was considered to be statistically significant. Furthermore, to illustrate the effect, we calculated both relative and absolute mean difference images. The overall results for the affected study population as well as the single-patient case studies are presented.

Results

Of the consecutive cohort of 339 patients, 44% (148) had clear visual signal voids on MR-AC_{DIXON} in the dental region as a result of a metallic implant. In 72/148 patients (49%), the signal voids exceeded the anatomical surface (Figure 1B). Four patients were excluded due to file corruption. The remaining 144 consecutive subjects with signal

voids of the dental region were analyzed (Table 1). Our inpainting method was able to automatically correct the signal voids in 98% of these patients (141/144). The correction method failed in the three cases due to abnormal location of the artifact causing it to be classified as part of the maxillary sinus (one patient) and failure to define the outer contour correctly (two FDG patients with unusually small outer artifacts). The assessment was done by visual inspection. Figure 3 shows an example of CT, Dixon, PET, and T1w images for a single patient with a large signal void in the dental region exceeding the anatomical surface (Group_{OUTER}). The relative and absolute changes in SUV following our correction method are exemplified for each of the groups in Figure 4. Figure 5 summarizes the relative changes in SUV_{MEAN} (ε_{mean}^{rel}) for all patients in both groups for the fully inpainted region and the reference regions in the masticatory muscles, cerebellum, tongue, and lower tongue (Additional file 1: Figure S1). The averaged results of the relative changes in SUV_{MEAN} (ε_{mean}^{rel}) and SUV_{MAX} (ε_{max}^{rel}) are summarized in Table 2. The ε_{mean}^{rel} plotted versus the size of the artifacts for the inpainted area is shown in Figure 6.

Patients with internal signal voids

The average size of the artifacts in Group_{INNER} was 6 mL (range, 1.6 to 16.6 mL). The mean SUV difference ($\varepsilon_{\text{mean}}^{\text{rel}}$) averaged across subjects in Group_{INNER} for the ROI covering the fully inpainted area was -57% (range -82% to -23%, Table 2). The tongue

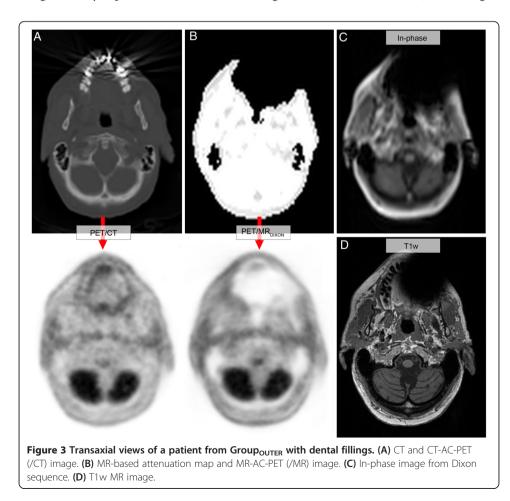

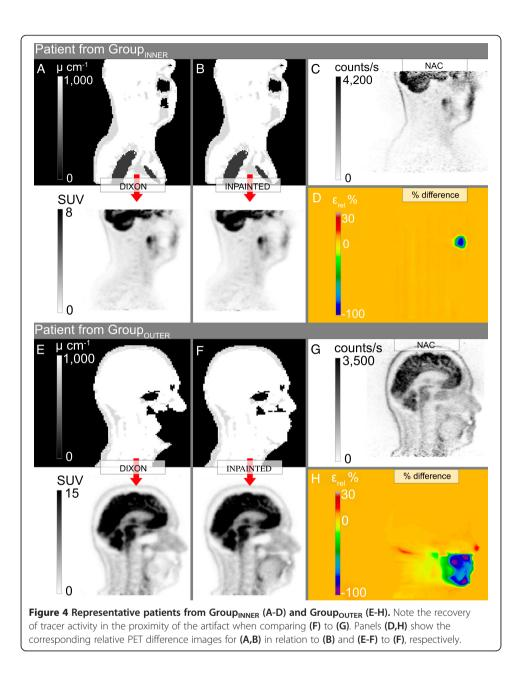

region was most affected by inpainting with an average relative change in uptake of -3.4% (range, -82% to 6.1%) for SUV_{MEAN}. In the masticatory muscles near the tongue, the bias was predominantly positive, as the average mean change was 0.5% (range, -2.8% to 4.5%), which is in contrast to the other regions where a negative bias was observed. In the regions further away (lower tongue and cerebellum), the mean relative difference were below -1.6% and -0.1%, respectively. In 11 patients, the SUV_{MEAN} in the lower tongue region changed by more than \pm 5% (range, -29% to 10%).

Patients with signal void affecting the exterior body contour

For the Group_{OUTER} patients, the size of the artifacts was much larger with a mean value of 133 mL (range, 8.7 to 520.8 mL). The ε_{mean}^{rel} was similar to the results of

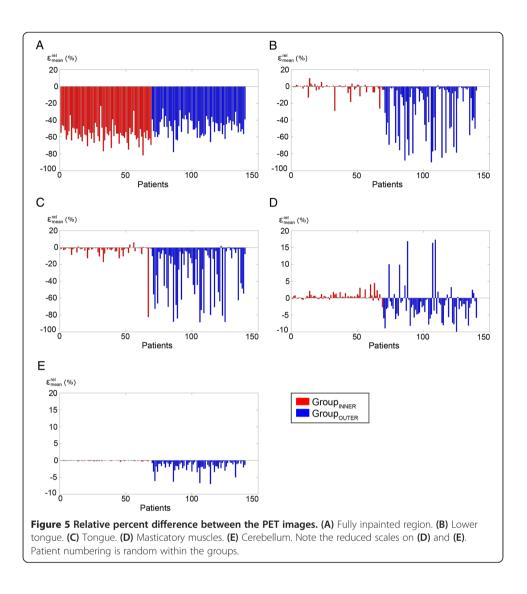

Group_{INNER} with -48% (range, -78% to -26%, Table 2). The ROI mostly affected by variations in AC was also in the tongue region, with an average mean change of -30% (range, -89% to 2.0%). In the regions near the tongue, e.g., the lower tongue and masticatory muscles, the average mean change was -29% and -1.8%, respectively. It is worth noting that the effects of the correction were also visible in the cerebellum, with an average mean change of -1.8% (range, -7.0% to 0.1%). The maximum difference of SUV_{MAX} was -11%. The bias was mainly negative in the masticatory muscles (mean, -1.8%), but for five of the patients the bias was positive. This concurs with the results from Group_{INNER}, however, on a much larger scale (range, 10% to 17%). Figure 7 shows results of a patient (Group_{OUTER}) where the bias in the artifact region was negative but positive in the adjacent reference region.

Across Group_{INNER} and Group_{OUTER}, the maximum relative change averaged across all subjects was -91% (± 8.3%) (range, -100% to -8.3%) in the fully inpainted region, whereby -100% indicates voxels with a total loss of PET activity. The SUV_{MEAN} values obtained with MR-AC_{DIXON} were statistically different from those obtained with MR-

ROI	ε ^{rel} (± std)%	Range [%]	$\varepsilon_{\rm max}^{\rm rel}$ (± std)%	Range [%]
Group _{INNER} : internal signal	void			
Inpainted area	-57 (10)	-82 to -23	-26 (11)	-49 to -3.3
Lower tongue	-1.6 (6.0)	-29 to 10	-1.0 (4.8)	-23 to 10
Tongue	-3.4 (10)	-82 to 6.1	-1.6 (8.6)	-70 to 4.5
Masticatory muscles	0.5 (1.0)	-2.8 to 4.5	0.3 (1.1)	-3.2 to 4.1
Cerebellum	-0.1 (0.1)	-0.4 to 0.0	0.0 (0.8)	-2.3 to 4.5
Group _{OUTER} : signal void affe	ecting exterior body cont	tour		
Inpainted area	-48 (10)	−78 to −26	-24 (10)	-58 to -5.4
Lower tongue	-29 (30)	-90 to 1.4	-23 (26)	-79 to 4.4
Tongue	-30 (29)	-89 to 2.0	-22 (25)	-84 to 3.4
Masticatory muscles	-1.8 (5.4)	-11 to 17	-2.7 (4.6)	-9.9 to 17
Cerebellum	-1.8 (1.6)	-7.0 to 0.1	-1.8 (2.2)	-11 to 2.4

Table 2 Averaged relative difference (ε_x^{rel}) (Equation 1) of SUV mean and max

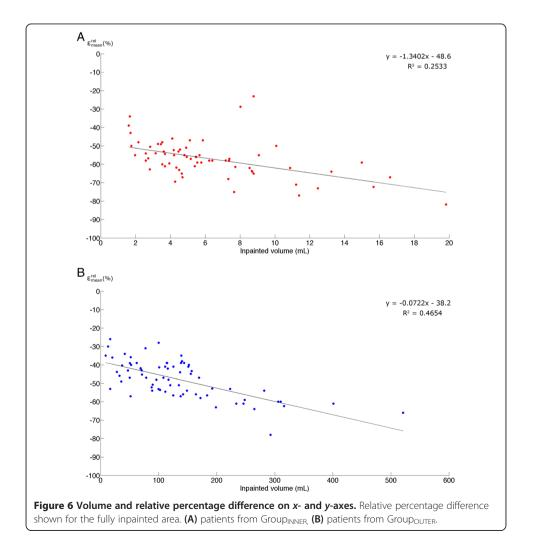

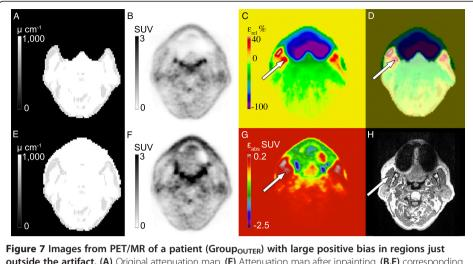

outside the artifact. (A) Original attenuation map. (E) Attenuation map after inpainting. (B,F) corresponding PET images following MR-AC. Note the recovery of PET signal in the dental region. (C) The mean relative difference image (ϵ_{rel}) for (B-F) in relation to (F). (G) Absolute difference image (ϵ_{abs}) for (B) to (F). Note the positive SUV region in the masticatory muscles. (D) A and C fused. (H) T1w MR image. Arrows point to the masticatory muscle.

 $AC_{INPAINTED}$ in the regions of the tongue, lower tongue, and the fully inpainted region (Wilcoxon, p < 0.01).

An illustrative case is shown in Figure 8. This patient had a 2.9-mL soft tissue lesion located to the left, caudally posterior in the body of the lingua and 25 mm outside the artifact region. The lesion was seen on both PET_{DIXON} and $PET_{INPAINTED}$. The SUV values were, however, markedly higher after correction (ε_{mean}^{rel} –19% and ε_{max}^{rel} –18%; ε_{mean}^{abs} –1 and ε_{max}^{abs} –1.7).

Discussion

This study examines the consequences of ignoring metal-implant-induced MR artifacts in the dental region for PET, measured using a combined PET/MR system with standard, vendor-supplied MR attenuation correction. The resulting estimated bias in AC-PET is severe in regions in and near the artifact regions.

Dental artifacts are considered a challenging problem to which no satisfactory solution is yet available [24]. Specialized multispectral MR sequences for imaging near metal [25] help improve the overall quality of the MR images. However, artifacts remain in metal, and the performance of multispectral sequences in the context of AC has not been studied. We note that this type of sequences requires long acquisition times (4 to 10 min has been reported even when using accelerated [26] or off-resonance suppressed schemes [27]), as compared to the 19 s acquisition time for the standard Dixon VIBE.

The effect of ignoring metal artifacts in PET/MR imaging of the head and neck region was studied also by Buchbender [28]. Their study included 19 patients with metal implants, 11 had dental work. The authors measured the SUV_{MEAN} in a volume of interest (VOI) inside all signal voids and found the values to be significantly lower in the artifact region than in the unbiased contralateral reference region (0.05 ± 0.07 versus 0.42 ± 0.22).

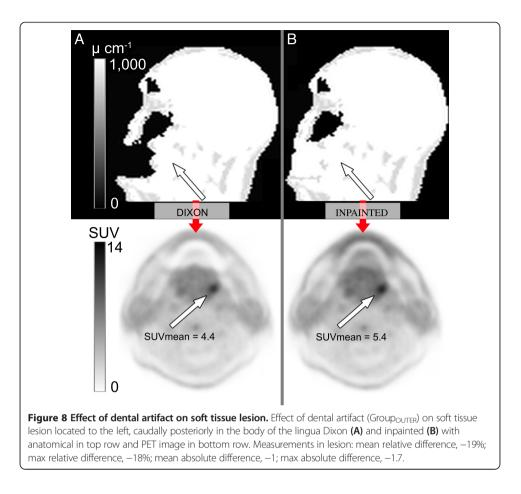

So far, 44% of our PET/MR patient population had a metal artifact due to dental implants in the MR-AC_{DIXON} image. Artifacts caused a regional bias in reconstructed activity mainly in the area of the signal void. The effect of the artifact decreased with the distance to the signal void in a non-simple pattern, and biased uptake regions were noticed in regions as far away as the cerebellum. The magnitude of the effect correlated with the actual size of the artifact (Figure 6), and for some artifacts, a complete loss of activity was observed (Figure 4). Of note, such artifacts will be detrimental for the use of PET/MR in a clinical setup where accurate PET measurements are important, such as in the case of response evaluation [15].

Our study included 144 patients and used an automatic algorithm for artifact correction, which is based on a combination of a template of likely artifact areas and a level set segmentation method that delineates the outer contour. The automated correction method was able to substantially reduce the artifacts in 98% of the included patients. The time to correct each attenuation map was about 1 min for the patients in Group_{INNER} and about 40 min for Group_{OUTER} using a standard MacBook Pro (Apple Inc., 1 Infinite Loop, Cupertino, CA, USA) and non-optimized code. It is, therefore, feasible to have images ready for reading with a delay less than an hour. This study included patients injected with five different tracers ([¹⁸F]-FDG, [¹⁸F]-FET, [¹¹C]-PiB, [⁶⁴Cu]-DOTATATE, and [⁶⁸Ga]-DOTATOC), so the method appears to be robust to the tracer type. The method only makes use of the NAC-PET image and the Dixon-water image to correct for the artifacts; both are readily available in all PET/MR exams, so the method does not require any extra scan time.

For both patient groups, the change in SUV_{MEAN} following correction was largest near the signal voids (tongue, -3.4% Group_{INNER}, -30% Group_{OUTER}), but for Group_{INNER} the difference decreased in the lower tongue (Table 2 and Figure 5). In regions further away, such as in the cerebellum, no significant differences between the PET values were seen (Figure 4D) as a result of the artifact correction in Group_{INNER}. In nine of the patients in Group_{INNER}, ε_{mean}^{rel} was lower than -5% in the lower tongue. This was due to the artifact region partly extending into the area of the ROI, resulting in subregions with large relative differences.

The size of the artifacts of the patients in Group_{OUTER} increased compared to the artifacts of Group_{INNER}. The resulting bias in AC-PET was severe in regions in and near the signal voids (Figure 4H). Note the similarity of tracer distribution of Figure 4F, G near and in the signal void suggesting that our method has recovered the PET signal with minimal bias.

Of note, the bias is present also in areas further away from the implants in Group_{OUTER} (cerebellum, $\varepsilon_{\text{mean}}^{\text{rel}}$ –1.8%, range, –7% to 0%; $\varepsilon_{\text{max}}^{\text{rel}}$ –1.8%, range, –11% to 2.4%). In selected cases, this bias may markedly affect regions used commonly as reference regions in kinetic modeling. In addition, the kinetic modeling will be biased even with artifact correction in place because of the systematic underestimation and radial bias of the tissue activity concentration from standard MR-AC due to the lack of bone [29].

Interestingly, a positive bias is observed in regions near the artifacts (Figure 7). As hypothesized in [30], this effect could be due to scatter correction. However, this was investigated using reconstructions with and without scatter correction, and the same positive bias was observed. We, therefore, conclude that this effect could be related to the impact of an erroneous attenuation correction on the OSEM reconstruction algorithm, a subject that could be further analyzed. The size of the positive bias is dependent on the size of the artifact. The positive bias was mainly present in regions with low tracer uptake. There was a maximum relative change of 35% in the left masticatory muscle in the sample Group_{OUTER} patient, but the absolute change was only 0.1 SUV in that specific voxel. The positive bias was mainly observed in the ROI placed in the masticatory muscles but was observed also in the lower tongue with a positive bias of 10% in a single patient as this ROI was placed directly in-between a bilateral dental artifact in an area with low tracer uptake (ε_{mean}^{abs} 0.14 SUV).

The metal artifacts are usually less severe in the CT images than in the MR-AC maps, since the number of voxels affected by the metal implant is much larger on MR than the actual implant (Figure 3A,B) [12]. Previous studies by Pauchard [11] have shown MR distortions to be dependent on the size and orientation of the implants with respect to the gradient field, so the overall artifact size cannot be predicted from the knowledge of the size of the implant as such. For example, two CT images from a PET/CT study of the same patient acquired 4 months apart suggest that the amount and location of the metal fillings is unchanged between the examinations since the streak artifacts are similar and the number of fillings is the same (Figure 9). However, the attenuation maps from the PET/MR scan of the susceptibility-induced artifacts varied.

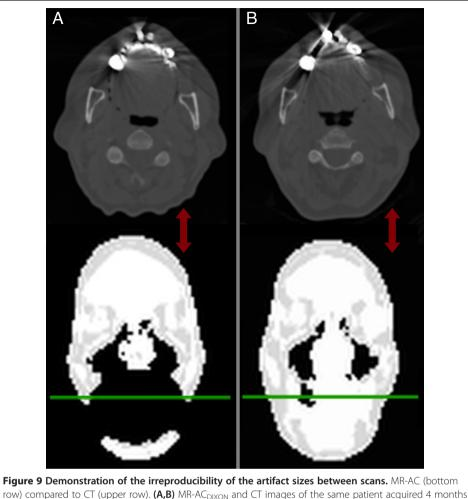



This is a problem that can have severe implications for follow-up examinations, which can be solved with our inpainting correction method.

The clinical interpretation of the tracer uptake patterns on AC-PET images is difficult in patients with large metal-induced artifacts. In one patient, the tracer uptake increased 19% after correction in a VOI with 50% isocontour levels defined encompassing an entire tumor, and this tumor was located outside the area spanned by the artifact (Figure 8). A tumor located inside the artifact area could potentially have a largely decreased contrast with possible implications for the clinical reading of the attenuation-corrected PET image as a result of the artifact as well as on the MR sequences.

This study has some limitations. First, the absence of a reference value for the correct attenuation map was addressed by visual inspection of each of the MR-AC_{INPAINTED} maps to ensure that the inpainting was done correctly. Furthermore, we manually corrected the artifacts in four patients from $\text{Group}_{\text{INNER}}$ and seven patients from $\text{Group}_{\text{OUTER}}$, and by comparing the MR-AC maps and their resulting AC-PET images, we found that our automatic correction method produced very similar results. However, despite careful inspection of the attenuation maps, it is not possible to determine the accuracy of the reported improvements without the reference data, as residual

errors introduced by the inpainting algorithm might affect the PET uptake. Further investigations using phantom data or simulated artifacts are required to assess the absolute bias.

Second, the ROI delineation was done partly on the anatomical MR images, which in some cases had severe signal voids. The correct delineation of the ROIs tongue and lower tongue was, therefore, challenged in 10% of the patients, as we had to draw the ROI on the corrected $PET_{INPAINTED}$ image instead. Third, we did not take the attenuation of bone and metal into account. Thus, the correction method outlined is an improvement of the quantitative measures of tissue activity concentration that will improve the clinical evaluation; but compared to a true AC estimates, there will still be a residual error. A related study where the much larger metal endoprosthesis was included only showed local differences to soft tissue only corrections [12], which leads to the conclusion that the overall effect would be minimal.

Conclusions

Metallic dental work causes severe signal voids on MR images. Subsequent artifacts on MR-AC attenuation maps and AC-PET images may exceed the actual fillings in size. The resulting bias in AC-PET is severe in regions in and near the signal voids. The bias depends on the size and location of the artifacts; in the patients with the largest type of artifacts, the bias is present also in areas further away from the dental fillings. As a consequence, the lesion uptake will be highly reduced inside or near the artifact (Figure 8) and could potentially be obliterated completely. The artifact regions on the attenuation maps can be assigned soft tissue attenuation values as a means of reducing artifact severity, as suggested in [12], but further work is necessary to confirm the absence of bias. Air-only (PET_{DIXON}) representations cannot be considered appropriate for clinical applications.

Additional file

Additional file 1: Figure S1. ROI delineation. (A) sagittal image showing the placement of the manually drawn ROIs: (B) 2D spherical ROI in the lower tongue (cyan), (C) 2D spherical ROI in the masticatory muscles (blue) and tongue (green), (D) 2D spherical ROI in the cerebellum (red).

Competing interests

The authors declare that they have no competing interests.

Authors' contributions

CL designed the study, managed the data, carried out the reconstructions and measurements, and drafted the manuscript. AH helped draft and revise the manuscript. FA participated in the design of the study and helped draft and revise the manuscript. SK, FL, TB, AK, and LH helped draft and revise the manuscript. IL, BF, and JR acquired the data and helped draft and revise the manuscript. All authors read and approved the final manuscript.

Acknowledgements

The PET/MR system at Rigshospitalet was kindly provided by the John and Birthe Meyer Foundation, Denmark.

Author details

¹Department of Clinical Physiology, Nuclear Medicine and PET, Rigshospitalet, University of Copenhagen, Blegdamsvej 9, 2100 Copenhagen East, Denmark. ²Department of Oncology, Rigshospitalet, University of Copenhagen, Blegdamsvej 9, 2100 Copenhagen East, Denmark. ³Department of Computer Science, University of Copenhagen, Universitetsparken 5, 2100 Copenhagen East, Denmark. ⁴Centre for Medical Physics and Biomedical Engineering, Medical University of Vienna, Waehringer Guertel 18-20/4L, Vienna A-1090, Austria.

Received: 6 November 2014 Accepted: 5 February 2015 Published online: 11 March 2015

References

- Hillner BE, Siegel BA, Liu D, Shields AF, Gareen IF, Hanna L, et al. Impact of positron emission tomography/ computed tomography and positron emission tomography (PET) alone on expected management of patients with cancer: initial results from the National Oncologic PET Registry. J Clin Oncol. 2008;26:2155–61.
- Beyer T, Townsend DW, Czernin J, Freudenberg LS. The future of hybrid imaging-part 2: PET/CT. Insights Imaging. 2011;2:225–34.
- Kinahan PE, Townsend DW, Beyer T, Sashin D. Attenuation correction for a combined 3D PET/CT scanner. Med Phys. 1998;25:2046.
- Bockisch B, Beyer T, Antoch G, Freudenberg LS, Kühl, H, Debatin JF, et al. Positron emission tomography/ computed tomography imaging protocols, artifacts, and pitfalls. Mol Imaging Biol. 2004;6:188–99.
- Pichler BJ, Kolb A, Nägele T, Schlemmer HP. PET/MRI: paving the way for the next generation of clinical multimodality imaging applications. J Nucl Med. 2010;51:333–6.
- Kjær A, Loft A, Law I, Berthelsen AK, Borgwardt L, Lofgren J, et al. PET/MRI in cancer patients: first experiences and vision from Copenhagen. Magn Reson Mater Phys, Biol Med. 2013;26:37–47.
- Purz S, Sabri O, Viehweger A, Barthel H, Kluge R, Sorge I, et al. Potential pediatric applications of PET/MR. J Nucl Med. 2014;55:32–9.
- 8. Ratib O, Nkoulou R. Potential applications of PET/MR imaging in cardiology. J Nucl Med. 2014;55:40-6.
- Drezga A, Barthel H, Minoshima S, Sabri O. Potential clinical applications of PET/MR imaging in neurodegenerative diseases. J Nucl Med. 2014;55:47–55.
- Hofmann M, Pichler B, Schölkopf B, Beyer T. Towards quantitative PET/MRI: a review of MR-based attenuation correction techniques. Eur J Nucl Med Mol Imaging. 2009;36:93–104.
- 11. Pauchard Y, Smith MR, Mintchev MP. Improving geometric accuracy in the presence of susceptibility difference artifacts produced by metallic implants in magnetic resonance imaging. IEEE Trans Med Imaging. 2005;24:1387–99.
- Ladefoged CN, Andersen FL, Keller SH, Löfgren J, Hansen AE, Holm S, et al. PET/MR imaging of the pelvis in the presence of endoprostheses: reducing image artifacts and increasing accuracy through inpainting. Eur J Nucl Med Mol Imaging. 2013;40:594–601.
- 13. Keller SH, Holm S, Hansen AE, Sattler B, Andersen F, Klausen TL, et al. Image artifacts from MR-based attenuation correction in clinical, whole-body PET/MRI. MAGMA. 2013;26:173–81.
- Bezrukov I, Schmidt H, Mantlik F, Schwenzer N, Brendle C, Schölkopf B, et al. MR-based attenuation correction methods for improved PET quantification in lesions within bone and susceptibility artifact regions. J Nucl Med. 2013;54:1768–74.
- 15. Wahl RL, Jacene H, Kasamon Y, Lodge MA. From RECIST to PERCIST: evolving considerations for PET response criteria in solid tumors. J Nucl Med. 2009;50:122–50.
- Ferlay J, Shin HR, Bray F, Forman D, Mathers C, Parkin DM. Estimates of worldwide burden of cancer in 2008: GLOBOCAN 2008. Int J Cancer. 2008;2010(127):2893–917.
- Platzek I, Beuthien-Baumann B, Schneider M, Gudziol V, Langner J, Schramm G, et al. PET/MRI in head and neck cancer: initial experience. Eur J Nucl Med Mol Imaging. 2013;40:6–11.
- 18. Ong CK, Chong VF. Imaging of tongue carcinoma. Cancer Imaging. 2006;6:186–93.
- 19. Kösling S, Knipping S, Hofmockel T. Imaging of nasopharyngeal diseases. HNO. 2009;57:813–24.
- 20. Delso G, Fürst S, Jakoby B, Ladebeck R, Ganter C, Nekolla SG, et al. Performance measurements of the Siemens mMR integrated whole-body PET/MR scanner. J Nucl Med. 2011;52:1914–22.
- 21. Martinez-Möller A, Souvatzoglou M, Delso G, Bundschuh RA, Chefd'hotel C, Ziegler SI, et al. Tissue classification as a potential approach for attenuation correction in whole-body PET/MRI: evaluation with PET/CT data. J Nucl Med. 2009;50:520–6.
- 22. Ladefoged CN. Automatic correction of dental artifacts in PET/MRI. In: Master thesis. University of Copenhagen: Department of Computer Science; 2013.
- 23. Chan TF, Vese LA. Active contours without edges. IEEE Trans Image Process. 2001;10:266-77.
- 24. Delso G, Carl M, Wiesinger F, Sacolick L, Porto M, Hullner M, et al. Anatomic evaluation of 3-dimensional ultrashort-echo-time bone maps for PET/MR attenuation correction. J Nucl Med. 2014;55:780–5.
- Carl M, Koch K, Du J. MR imaging near metal with undersampled 3D radial UTE-MAVRIC sequences. Magn Reson Med. 2013;67:27–36.
- 26. Hargreaves BA, Chen W, Lu W, Alley MT, Gold GE, Brau AC, et al. Accelerated slice encoding for metal artifact correction. J Magn Reson Imaging. 2010;31:987–96.
- 27. den Harder JC, van Yperen GH, Blume UA, Bos C. Off-resonance suppression for multispectral MR imaging near metallic implants. Magn Reson Med. 2015;73:233–243.
- Buchbender C, Hartung-Knemeyer V, Forsting M, Antoch G, Heusner TA. Positron emission tomography (PET) attenuation correction artefacts in PET/CT and PET/MRI. Br J Radiol. 2013;86:20120570.
- 29. Andersen FL, Ladefoged CN, Beyer T, Keller SH, Hansen AE, Højgaard L, et al. Combined PET/MR imaging in neurology: MR-based attenuation
- correction implies a strong spatial bias when ignoring bone. Neuroimage. 2014;84:206–16.
- Schramm G, Maus J, Hofheinz F, Petr J, Lougovski A, Beuthien-Baumann B, et al. Evaluation and automatic correction of metal-implant-induced artifacts in MR-based attenuation correction in whole-body PET/MR imaging. Phys Med Biol. 2014;59:2713–26.